International Journal of Science and Research (IJSR)

ISSN (Online): 2319-7064

Index Copernicus Value (2016): 79.57 | Impact Factor (2015): 6.391

Successful Myomectomy in Early Pregnancy for a Large Asymptomatic Uterine Myoma: Case Report

Juhul Patel¹, Sumana Manohar²

¹MBBS, DGO, DHHM, DMLS., Senior Resident, Department of OBGY, Apollo Hospital, Chennai, India

²MB, FRCOG, Senior Consultant, Department of OBGY, Apollo Hospital, Chennai, India

Abstract: The decision of myomectomy is not usually taken by OBG specialist for uterine fibroids during pregnancy because of its complications which become life threatening at times. This is why it is generally delayed until after delivery. The current case was a large, asymptomatic subserous uterine myoma of 17 cm diagnosed during pregnancy by ultrasound and successfully managed by antepartum myomectomy retaining the fetus alive in utero at 13-14 weeks gestation. This case demonstrates that myomectomy during pregnancy in special circumstances in selected cases to prevent forthcoming events adversely affecting mother and fetus can be considered.

Keywords: Pregnancy, uterine myoma, myomectomy

1. Introduction

The prevalence of uterine myomas during pregnancy is estimated to be 0.3% to 2.6%, of which 10% result in pregnancy complications [1]. Although leiomyomas are usually asymptomatic during pregnancy however they may complicate its course. The complications include first trimester losses, pressure symptoms caused by the myoma on the mother and fetus, pain of "red degeneration", premature labor, premature rupture of membranes, malpresentation, retained placenta, postpartum hemorrhage and uterine torsion [2]. The size, location, number of fibroids and their relation to the placenta are critical factors. Ultrasound scanning plays a central role in diagnosing and monitoring fibroids during pregnancy and in determining the relative position of the fibroids to the placenta. The management of leiomyoma during pregnancy is medical, but, in rare circumstances, surgical intervention and myomectomy may be required [3].

2. Patient and Observation

A 33 year old pimigravida presented to our hospital at period of gestation 14 weeks 1days for routine antenatal examination. On examination her height of uterus was found to be 30-32 weeks gestational size. On vaginal examination we could feel the uterus separately of about 12-14 weeks gestational size, beside this a huge mass of about 17 cm diameter filling whole abdomen was felt separately. Ultrasonography showed an intrauterine viable fetus of 13 weeks 2 days Gestation with a large well defined hypoechoic abdominopelvic mass measuring 17x10 cm with minimum vascularity seen which was extending from left adnexa to left side of abdominal cavity up to left hypochondrium . Patient was counselled regarding all possible outcomes of pregnancy along with this mass and she agreed to undergo exploratory laparotomy. On laparotomy a huge subserosal left False broad ligament fibroid arising from Left lateral surface of size 20x15 cm was found and removed (Figure 1, Figure 2). Following leiomyoma removal haemostasis was carefully achieved. Fetal monitoring by ultrasonography was carried out immediately after surgery and fetus was found viable. Postoperative period was uneventful and patient was given tocolysis for 3 days with uterine relaxants and micronized progesterone was continued for 4 weeks. Patient was discharged on 3rdpost operative day and followed up using ultrasonography 4th weekly. Patient delivered vaginally at term without any complications.

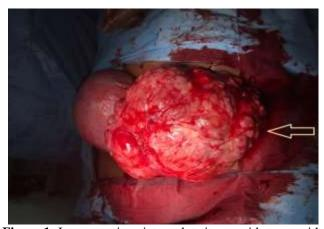

Figure 1: Intraoperative picture showing gravid uterus with large broad ligament myoma (arrow)

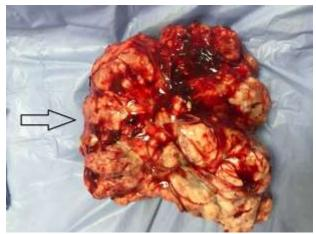

Figure 2: The large 2.5 kg fibroid

Volume 7 Issue 3, March 2018 www.ijsr.net

Licensed Under Creative Commons Attribution CC BY

Paper ID: ART2018924 DOI: 10.21275/ART2018924 1146

International Journal of Science and Research (IJSR)

ISSN (Online): 2319-7064

Index Copernicus Value (2016): 79.57 | Impact Factor (2015): 6.391

3. Discussion

Controversy persists among reports of myomectomy being performed during pregnancy. The management of uterine leiomyoma during pregnancy is largely expectant and its surgical removal is generally delayed until after delivery [3]. Mortality and morbidity are slightly higher in myomectomy in the gravid uterus as compared to non-gravid uterus [2]. There is increased vascularity of the gravid uterus, thus myomectomy performed in pregnancy has been reported to be associated with greater risk of haemorrhage and the need for blood transfusion. Additional to the general risks of myomectomy is the risk of abortion which occurs in 18% to 35% of cases. An incomplete abortion may also result in severe endometritis especially if a communication channel to the recently enucleated fibroid bed is present [2].

In our case 33 year old lady presented to usfor her antenatal examination at 13 weeks 2 days and was diagnosed with large abdominopelvic mass on ultrasonography. Although our patient was asymptomatic but we could not categorically rule out ovarian origin of the mass. After explaining the risks associated with such a large mass patient gave consent for exploratory laparotomy and myomectomy was done. The subserosal location made it easier to remove the fibroid and hypercoagulability of pregnancy contributed to the ease in achieving hemostasis which further contributed to safety of the procedure.

A reported myomectomy during early pregnancy was in women from Latin America [4] presented with progressively worsening lower abdominal pain, needed laparotomy at 15 weeks gestation a pedunculated myoma showing degenerative changes in the fundus of the uterus was excised successfully and the pregnancy progressed normally. However in patients like our own a timely and well planned myomectomy can be an option offered to the patient, avoiding morbidity and mortality associated with emergency procedures.

4. Conclusion

In conclusion the decision to perform a myomectomy during pregnancy should be based upon the fibroid size, location and its rapid growth to prevent various possible forthcoming adverse events. Therefore, a carefully planned myomectomy in huge myomas in selected cases is an appropriate low morbidity option which can be offered to the patient.

References

- [1] N. P. Cooper and S. Okolo, "Fibroids in pregnancy—common but poorly understood," Obstetrical and Gynecological Survey, vol. 60, no. 2, pp. 132–138, 2005.
- [2] J. P. Phelan, "Myomas and pregnancy," Obstetrics and Gynecology Clinics of North America, vol. 22, no. 4, pp. 801–805, 1995.
- [3] F. S. Suwandinata, S. E. Gruessner, C. O. Omwandho, and H. R. Tinneberg, "Pregnancy-preserving myomectomy: preliminary report on a new surgical technique," European Journal of Contraception and Reproductive Health Care, vol. 13, no. 3, pp. 323–326,

- 2008, Erratum in: European Journal of Contraception and Reproductive Health Care, vol. 13, no. 4, p. 438, 2008.
- [4] M. Bonito, L. Gulemì, R. Basili, and D. Roselli, "Myomectomy during the first and second trimester of pregnancy," Clinical and Experimental Obstetrics and Gynecology, vol. 34, no. 3, pp. 149–150, 2007.

Volume 7 Issue 3, March 2018 www.ijsr.net

Licensed Under Creative Commons Attribution CC BY

Paper ID: ART2018924 DOI: 10.21275/ART2018924 1147