

Image 4: Upper ureteric stricture on PCN

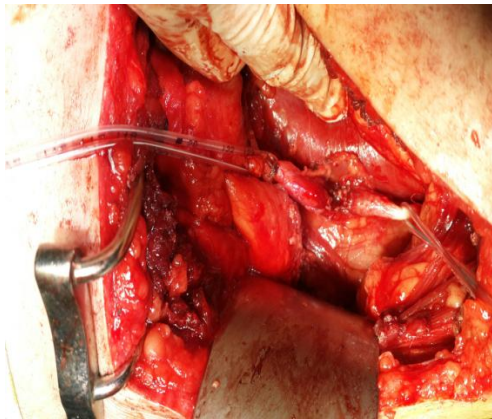

Image 5: Upper Uretric Stricture

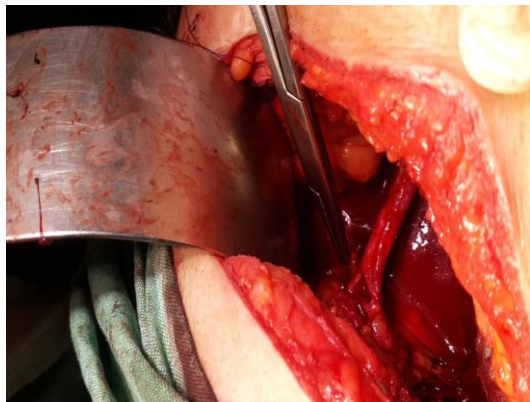

Image 6: Ureteroureterostomy

References

- [1] Mate-kole MO, Yeboah ED, Afram RK, Ghosh TS. Anuric acute renal failure due to bilateral ureteric ligation during abdominal hysterectomy. *Int j Gynecol Obstet* 1993; 41: 67-73.
- [2] Rafique M and Arif MH. Management of iatrogenic ureteric injuries associated with gynecological surgery. *Int Urol Nephrol* 2002; 34: 31-34.
- [3] Drake MJ and Noble JG. Ureteric trauma in gynecological surgery. *Review. Int Urogynecology J* 1998; 9:108-117.
- [4] Aslan P, Brooks A, Drummond M, Woo H. Incidence and management of gynecological related ureteric injuries. *Aust N Z J Obstet Gynaecol* 1999; 39: 178-81
- [5] Liapis A, Bakas P, Giannopoulos V, Creasas G. Ureteral injuries during gynecological surgery. *Int Urogynecol J Pelvic Floor Dysfunct* 2001; 12:391-3.
- [6] Smith RB, Ehrlich RM, Taneja SS. *Complications of urologic surgery: prevention and management.* Philadelphia: WB Saunders 2001.
- [7] Kuno K, Menzin A, Kauder HH, Sison C, Gal D. Prophylactic ureteral catheterization in gynecologic surgery. *Urology* 1998; 52:1004-8.
- [8] Piscitelli JT, Simel DL, Addison WA. Who should have intravenous pyelograms before hysterectomy for benign disease? *Obstet Gynecol* 1987; 69:541-5.
- [9] Blandy JP, Badenoch DF., Fowler CG, Jenkins BJ. and Thomas NWM.: Early repair of iatrogenic injury to the ureter or bladder after gynecological surgery. *J. Urol.* 1991 146: 761-766
- [10] Flynn JT, Tiptaft RC, Woodhouse CR.J, Paris AMI. and Blandy J P.: The early and aggressive repair of iatrogenic ureteric injuries. *Brit. J. Urol.* 1979; 51:454-458
- [11] Carley ME, McIntire D, Carley JM, Scaffer J. Incidence, risk factors and morbidity of unintended bladder or ureter injury during hysterectomy. *Int J Pelvic F Dys* 2002; 13: 18-21
- [12] Cormio L, Ruutu M, Traficante A, Battaglia M, Selvaggi FP. Management of bilateral ureteric injuries after gynecological and obstetric procedures. *Int Urol Nephrol* 1993; 25: 551-55
- [13] Somerville CA, Chmiel R, Niall JF. et al: Nondilated urinary tract obstruction. *Med J Aust* 1992; 156:721-723.
- [14] Harshman MW, Pollack HM, Banner MP. And Wein AJ.: Conservative management of ureteral obstruction secondary to suture entrapment. *J. Urol.* 1982; 127: 121-126
- [15] Lask D, Abarbanel I, Luttwak Z, Manes A, Mukamel E. Changing trends in the management of iatrogenic ureteral injuries. *J Urol* 1995; 154:1693-5
- [16] Matthew B. K. Shaw, Mark Tomes, David A. Rix, Trevor J. Dorkin, Lakkur N. S. Murthy, and Robert S. Pickard .The management of bilateral ureteric injury following radical hysterectomy *Adv Urol.* 2008; 2008: 524919. Published online 2008 June 18. doi: 10.1155/2008/524919
- [17] Hurt WG. *Urogynecologic surgery.* Philadelphia: Lippincott-Williams & Wilkins; 2000
- [18] Neuman M, Eidelman A, langer R, et al. Iatrogenic injuries to the ureter during gynecological and obstetric operations, *Surg gynecol obstet* 1991; 173:268-272
- [19] Daly J, Higgins KA: Injury to the ureter during gynecologic surgical procedures. *Surg Gynecol Obstet* 1988; 167:19-22.
- [20] Abboudi H1, Ahmed K, Royle J, Khan MS, Dasgupta P, N'Dow J. Ureteric injury: a challenging condition to diagnose and manage. *Nat Rev Urol.* 2013 Feb; 10(2):108-15. doi: 10.1038/nrurol.2012.254. Epub 2013 Jan 15.
- [21] Al-Awadi K1, Kehinde EO, Al-Hunayan A, Al-Khayat A. Iatrogenic ureteric injuries: incidence, aetiological factors and the effect of early management on subsequent outcome. *Int Urol Nephrol.* 2005; 37(2):235-41.