

A Rare Presentation of Human Parvovirus B19 in a Child with Sickle Cell Disease: Case Report and Review of the Literature

Magbul H. Maghfuri¹, Magda A. Khazbak², Mariam A. Belail³, Alaa A. Hakami⁴, Mohammed Y. Suhaqi⁵,
Mohammed A. Tawhari⁶, Muteb B. Zabbani⁷

¹Consultant pediatric nephrologist, Saudi Commission for Health Specialties, and head of pediatric department of King Fahd Central Hospital – Jazan at KSA

²Consultant Pediatrician, Saudi Commission for Health Specialties and Professor of Pediatrics

³Pediatric Nephrology Specialist, Saudi Commission for Health Specialties

⁴ Pediatric Program Resident, Saudi Commission for Health Specialties

⁵Pediatric Program Resident, Saudi Commission for Health Specialties

⁶ Pediatric Program Resident, Saudi Commission for Health Specialties

⁷Pediatric Program Resident, Saudi Commission for Health Specialties

[All from Pediatric Department of King Fahd Central Hospital– Jazan, KSA]

Abstract: A typical hemolytic uremic syndrome [aHUS] has been conventionally defined by the triad of microangiopathic hemolytic anemia, thrombocytopenia and renal failure without the known infectious triggers. It is considered as a form of thrombotic microangiopathy [TMA], the other form is thrombotic thrombocytopenic purpura [TTP]. A 6-year old Saudi boy who is a known case of sickle cell disease, was hospitalized for sequestration crisis. He developed acute renal failure, [ARF] accompanied by hemodynamic instability resulting from dehydration of gastritis and hypovolemia of sequestration crisis, thrombocytopenia, leukocytosis, and hemolytic anemia following a short episode of abdominal pain. In the next few days of, what initially appeared as typical splenic sequestration, and prerenal failure, this patient developed persistent renal failure after correction of dehydration and packed red cell transfusion. We report here a case of parvovirus B 19 infection that was complicated with hemolytic uremic syndrome that manifested by triad of (hemolytic anemia, thrombocytopenia and acute renal failure), in a case of sickle cell disease. Herein, positivity of parvovirus B19, a common cause of aplastic crises in sickle cell disease, was associated with HUS.

Keywords: SCD, sequestration crises, HUS, parvovirus infection B 19.

Abbreviations:

SCD: sickle cell disease

HUS: hemolytic uremic syndrome

aHUS: atypical hemolytic uremic syndrome

TMA: thrombotic microangiopathy

TTP: Thrombotic Thrombocytopenic Purpura

FFP: fresh frozen plasma

PRBCs: packed red cell transfusion

MAHA: microangiopathic hemolytic anemia

1. Introduction

Thrombotic microangiopathy (TMA) in patients with sickle cell disease (SCD) is a rare complication. These patients manifest microangiopathic haemolytic anemia (MAHA) with laboratory evidence of haemolytic anemia, schistocytosis, and thrombocytopenia [1]. Traditionally, HUS had been divided into diarrhea-positive and diarrhea-negative HUS. The former, also referred to as typical HUS. All other causes of HUS were referred to as atypical HUS or assigned to the diarrhea-negative HUS.

Currently, HUS is divided into: Primary causes without coexisting disease, such as cases due to complement

dysregulation (also referred to as atypical HUS) [2], Complement gene mutations [3], antibodies to complement factor H and secondary causes: mainly due to infections or drugs.

Hemolytic-uremic syndrome is a leading cause of acute renal failure in infants and young children. It is traditionally defined as a triad of acute renal failure, microangiopathic hemolytic anemia and thrombocytopenia that occur within a week after prodromal hemorrhagic enterocolitis [4]. Atypical hemolytic uremic syndrome is called if these manifestations occurred without the known infectious triggers a HUS is considered a form of TMA [5]

2. Case Summary

A 6-year old, Saudi boy, known as a case of sickle cell disease, was diagnosed 6 months back during an episode of pain crisis. He is on regular follow up, prophylactic antibiotics and folic acid. He presented with history of recurrent vomiting, he vomited meal content. It was non-projectile, non bilious vomiting, not associated with diarrhea or fever, not preceded by history of cough or runny nose.

Volume 6 Issue 5, May 2017

www.ijsr.net

Licensed Under Creative Commons Attribution CC BY

On examination: looked unwell, lethargic, dehydrated with splenomegaly 4 cm below costal margin. Other systemic examination was unremarkable. He was admitted to pedia ward on 9 april 2017 as a case of sickle cell disease, gastritis, sequestration crisis and ARF..Lab result : HGB:4.3 g/dl, reticulocyte count:17%,WBC : 12.09 x10⁹/L PLT: 158 x10⁹/L [figure 1]. Renal function test showed high

creatinine :121 mmol/l,and high BUN :9.9 mmol/l [figure 2], Na+:137 mmol/l, K+:4.4mmol/L. PTT was normal: 26.4,with a normal fibrinogen : 350 ug/L,while D-Dimer1.842 u/l was high, LDH :774U/L was high, liver function test : ALT:22U/L (normal), AST: 46U/L(high).

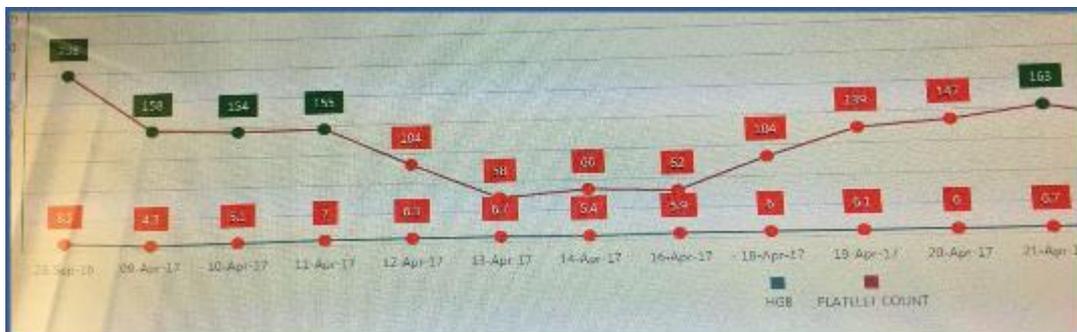

Figure 1: Showed trend of HGB & PLT throughout admission (HGB at time of admission was 4.3 g/dl & in spite of frequent blood transfusion, hemolysis ongoing and HGB not increase more than 6 g/dl, PLT initially was normal, on 3rd day of admission dropped while spleen regressed)

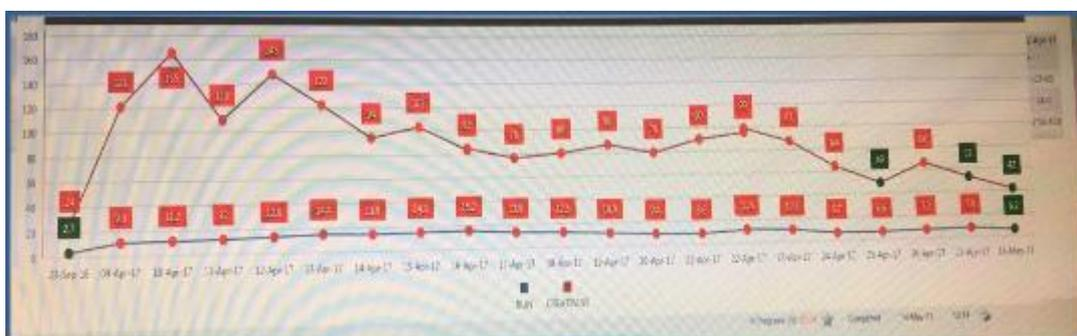

Figure 2: Showed trend of BUN & creatinin throughout admission

Management was initiated by hydration, PRBC's transfusion. Hospital course

After hydration and PRBC'S transfusion, renal function was still impaired in spite of good hydration status. So, seen by pediatric nephrology team, and initial impression was pre-renal ARF secondary to dehydration VS sickle cell nephropathy. They advised for fluid challenge test, sepsis work up and good antibiotic coverage, frequent assessment of clinical condition (hydration status) and laboratory results. Two days later, in spite of this management, still renal function was impaired. On 3rd day of admission (12 April 2017) while spleen was regressing, platelet dropped from 158 to 104 x 10⁹/L, then to 55, 66, 62 x 10⁹/L. There was ongoing hemolysis in spite of normalized size of spleen. Patient was seen by pediatric nephrology consultant and he diagnosed the case as HUS most likely atypical type.

Peripheral blood smear was requested as well as a sample for ADAMTS-13 to rule out TTP. Peripheral blood smear showed: normochromic normocytic anaemia with features of haemolytic anaemia, suggestive of microangiopathic hemolytic anaemia (MAHA). [picture 1]



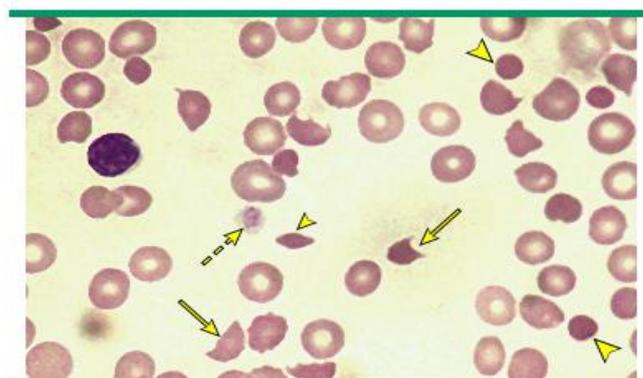

Picture 1: Peripheral blood smear showed picture of microangiopathic hemolytic anemia MAHA (presence of schistocytes > 6%)

Abdomen US [picture 2] showed average size of kidneys (RT 7.4, LT 7.3 cm, bipolar), shape and parenchymal thickness of both kidneys showing mild increased echogenicity, accentuated medullary pyramids with slightly decreased cortico-medullary differentiation.



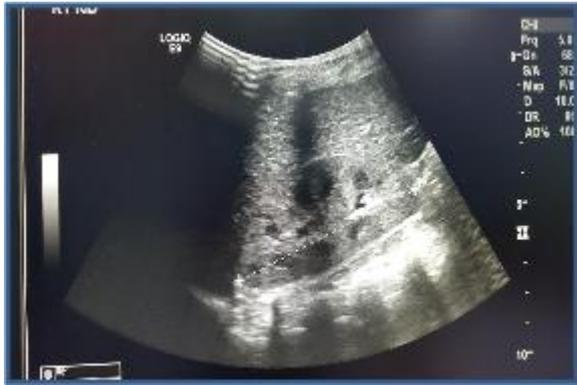

Picture 2: Abdomen US showed RT kidney

FFP was initiated twice / day, urgent referral to tertiary center was done, for possible renal biopsy as a case of atypical HUS and for genetic study and further management.

Patient developed fever in hospital, high grade, persistent & there was no clear source for this fever. So, sepsis work up and virology study were requested by pediatric ID team. Parvovirus B 19 result came +ve. Later on, ADAMTS-13 activity and antigen result came within normal range, so TTP was ruled out. All was in favor of aHUS (negative diarrhea, and not associated with known triggering systemic illness).

3. Discussion

To the best of our knowledge, this is a rare presentation of parvovirus B19 in SCD children
Few studies mentioned in literature that were similar to our case [5]

Hartel C, et al, 2007, reported renal complication associated with human parvovirus B 19 infection in early childhood in a previously healthy two- year old girl who presented with proteinuria and macroscopic hematuria.[6]

Orimo K, et al, reported prolonged anemia by superinfection of parvovirus B19 in a boy with entero hemorrhagic E.coli O157 – associated HUS in a 3- year old boy.[7]

Seward EW et al, 1999, reported HUS following human parvovirus infection in a previously fit adult.[8]

This particular case is further complicated by likely classification as 'atypical' HUS on the basis of his non-diarrheal presentation. Most commonly it is a secondary complication of intestinal infection with verotoxigenic *E. coli* O157 (or V-TEC), HUS is usually preceded by a diarrhoeal episode which was absent in this case.[9]The later laboratory results revealing a pronounced thrombocytopenia are more characteristic of HUS, as is the very low red blood cell Hb and highly elevated liver function tests, indicating liver involvement. HUS is also usually associated with raised creatinine levels, which remained raised after good hydration for the duration of this patient's supervision. In addition the increased reticulocytic count, however, was sufficient to change the focus of treatment to likely aHUS[10]

Among the factors which have been linked with a worsening prognosis of HUS, which can be fatal in 5 – 10% of cases, is pre-treatment with antibiotics. The early treatment of this case as possible sepsis, while entirely appropriate given the clinical presentation, may well have exacerbated the course of his illness. The authors would certainly not advocate reducing vigilance to the possibility of aHUS in young children with no diarrhea. It remains important to maintain an open verdict if the signs are not typical. This is especially apparent in the case of an atypical presentation of HUS which, although rare, is a serious and life threatening disease and delayed recognition or inappropriate treatment can significantly worsen the outcome.[11]

Finally it is still uncertain as to how this case should be classified. Several authors have made the distinction that non-diarrhoeal HUS should be considered as 'atypical' with a distinct pathology unrelated to bacterial infection and a genetic component involving complement factors. Other point of view is that, the presence of *parvovirus B19* should exclude this case as 'atypical HUS'. The distinction is an important one from the point of view of the patient, since non-typical HUS cases are susceptible to recurrence.

The severity of aHUS and its frequent non-specific presentation means that a high index of clinical suspicion must always be maintained for any similar case presenting without diarrhea.

4. Conclusion

We herein describe a case of aHUS that was misdiagnosed as sequestration crisis with gastritis & ARF secondary to pre – renal cause (dehydration). This case stresses the fact that hemolytic anaemia, thrombocytopenia and ARF support HUS till proven otherwise. Significant value is added to this case because of positivity of human parvovirus B 19 which is a rare cause of HUS.

5. Consultations

- Pediatric nephrology
- Pediatric infectious disease
- Pediatric hematology

6. Consent

Written informed consent for publication of this case report and corresponding images was obtained from the patient's parents.

References

- [1] Noris M, Remuzzi G. Hemolytic uremic syndrome. *J Am Soc Nephrol* 2005; 16:1035.
- [2] Loirat C, Frémeaux-Bacchi V. Atypical hemolytic uremic syndrome. *Orphanet J Rare Dis* 2011; 6:60.
- [3] Loirat C, Fakhouri F, Ariceta G, et al. An international consensus approach to the management of atypical hemolytic uremic syndrome in children. *Pediatr Nephrol* 2016; 31:15.

- [4] Mijatovic D, Blagaic A and ZupanZ. Severe form of hemolytic-uremic syndrome with multiple organ failure in a child: a case report
<https://f1000research.com/articles/3-79/v1>
- [5] Satheesh Chonat, Sh Chandrakasan, Karen A Kalinyak et al. Atypical hemolytic uremic syndrome in a patient with sickle cell disease, successfully treated with eculizumab
BJH, 2016, 175, 733-747
- [6] Härtel C, Herz A, Vieth S, Lensing C, Schultz C. Klin Padiatr. 2007 Mar-Apr; 219(2): 74-5. PMID: 17405071
- [7] K Orimo et al. Eur J Pediatr 168 (4), 501-502. 2008 Jul 16.
- [8] Seward EW, et al. Nephrol Dial Transplant.
- [9] Lynn RM, O'Brien SJ, Taylor CM, Adak GK, Chart H, Cheasty T, Coia JE, Gillespie IA, Locking ME, Reilly WJ: Childhood hemolytic uremic syndrome, United Kingdom and Ireland. Emerg Infect Dis. 2005, 11: 590-596.
- [10] Dragon-Durey MA, Fremeaux-Bacchi V: Atypical haemolytic-uraemic syndrome and mutations in complement regulator genes. Springer Semin Immunopathol. 2005, 27: 359-374. 10.1007/s00281-005-0003-2.
- [11] Koenig M, Roy M, Baccot S, Cuilleron M, de Filippis JP, Cathebras P: Thrombotic microangiopathy with liver, gut, and bone infarction (catastrophic antiphospholipid syndrome) associated with HELLP syndrome. Clin Rheumatol. 2005, 24: 166-168.

